

Interim MRI safety analysis from a 76-week Phase 3 clinical trial of simufilam in Alzheimer's Disease

Luc Bracoud¹, Joyce Suhy², Laura Rodriguez³, Lindsay H. Burns³ and James W. Kupiec³ ¹ Clario, Lyon, France; ² Clario, San Mateo, CA; ³ Cassava Sciences, Inc., Austin, TX, USA

CLARIO

BACKGROUND

Simufilam is a novel drug candidate being evaluated in a Phase 3 clinical program in patients with mild-to-moderate Alzheimer's disease (AD) dementia. This oral small molecule targets an altered form of filamin A (FLNA) found in AD. The drug disrupts FLNA's aberrant linkage to the α 7 nicotinic acetylcholine receptor (α 7nAChR), thereby blocking soluble amyloid beta₁₋₄₂ (A β_{42})'s signaling via the α 7nAChR that hyperphosphorylates tau. Simufilam also disrupts aberrant linkages of FLNA with toll-like receptor 4 (TLR4) and other inflammatory receptors to prevent their activation by $A\beta_{42}$, suppressing neuroinflammation.

RESULTS

Of the 222 patients in the volumetric MRI sub-study, 181 reached Week 40 by September 1, 2023, and evaluable safety reports were issued for 180 patients.

Representative MRI findings of new MCHs and CSS

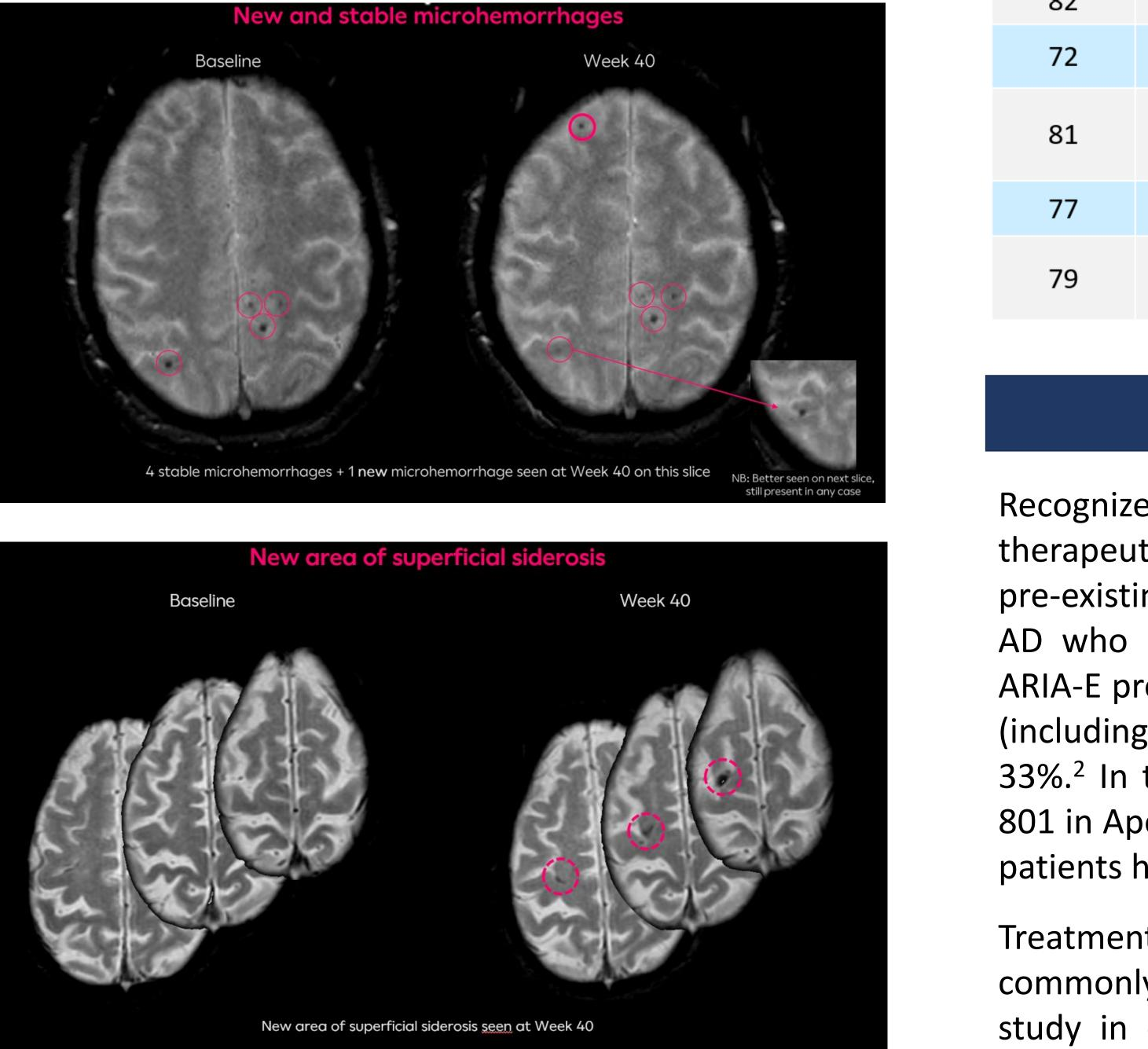

Patients without MCHs at Screening who developed MCHs by Week 40

AGE	SEX	ApoE	Anti-platelet or Anti-coagulants	Miscellaneous
71	Μ	e3/e3		
63	F	e4/e4	ASA 81 mg QD	
82	F	e3/e4	ASA 81 mg QD	
72	Μ	e3/e4	ASA 81 mg QD	
81	F	e3/e3	ASA 325 mg QD Plavix 75 mg QD	Right MCA stroke (Wk 25)
77	М	e2/e4		
79	F	e3/e3		Unifocal CSS at screening

Patients enrolled in one of the Phase 3 studies at selected research sites could also participate in an optional, volumetric MRI sub-study to investigate anatomical correlates of disease progression.

OBJECTIVE

To evaluate interim, blinded MRI data for the presence of treatment-emergent amyloid-related imaging abnormalities (ARIA) in Alzheimer's patients enrolled in an on-going Phase

STUDY DESIGN

A global 76-week Phase 3 clinical study (REFOCUS-ALZ) is

3 clinical trial of simufilam.

DISCUSSION

Recognized risk factors for ARIA include exposure to therapeutic anti-AB monoclonal antibodies, the presence of pre-existing MCHs and ApoE4 carrier status. In patients with AD who have not been administered anti-A β antibodies, ARIA-E prevalence is < 0.1% to 0.8%, and ARIA-H prevalence (including both MCHs and CSS) ranges between 9.2% and 33%.² In the APOLLOE4 Phase 3 trial of the oral drug ALZ-801 in ApoE4/4 homozygotes, baseline MRIs showed 32% of patients had MCHs and 9% had superficial siderosis.³

Treatment-emergent ARIA-H in clinical AD studies is also commonly observed. In the CLARITY (lecanemab) Phase 3 study in early AD, the treatment-emergent incidences of MCHs and CSS in patients on placebo were 7.6% and 2.3%, respectively, over 18 months⁴.

evaluating the safety and efficacy of twice-daily simufilam, 50 and 100 mg vs. placebo (1:1:1 randomization), to slow cognitive and functional decline in >1,000 patients with mildto-moderate AD (NCT05026177). Enrolled AD patients, ages 50-87, presented clinically with Stage 4 or 5 on the Alzheimer's disease continuum (NIA–AA 2018¹), an MMSE \geq 16 and \leq 27, a CDR Global Score of 0.5, 1 or 2, and either confirmed PET or fluid biomarker evidence of AD pathophysiology prior to randomization.

Significant vascular pathology on screening MRI was exclusionary. A protocol amendment provided additional examples of vascular pathology, including \geq 10 microhemorrhages (MCHs), cortical superficial siderosis (CSS), or extensive white matter lesions (i.e., Fazekas grade 3).

The volumetric MRI sub-study is investigating anatomical correlates of disease progression (brain volume, including whole brain, ventricles and hippocampus). Patients are scanned at screening, Week 40 and Week 76.

METHODS

• ARIA-E was not observed in any patients.

• No clinically significant findings were identified in 160 patients (89%) at screening or Week 40.

• 13 patients (7%) had clinically significant findings at screening that persisted at Week 40, including infarcts (n=7), unifocal CSS (n=4), multifocal CSS (n=1), or other abnormalities (n=1).

• 7 patients (4%) had new clinically significant findings at Week 40, including: cortical or lacunar infarcts (n=3); CSS in patients with either pre-existing CSS in other areas and/or ≥ 4 MCHs at screening (n=3); and one case of unifocal CSS in a patient with an e4/e4 ApoE genotype.

• At screening, 71% of patients did not exhibit MCHs; 19% had 1-4 MCHs, 6% had 5-9 MCHs and 4% had \geq 10 MCHs. Of those without MCHs at screening, 95% did not develop new MCHs, while 5% had 1 or 2 (no predominant ApoE) genotype). Overall, 85% of patients did not develop new In this interim, blinded MRI cohort, ARIA-E was not observed in any patient, while ARIA-H was observed in 29% of patients at screening. The absence of treatmentemergent ARIA-E is consistent with simufilam's mechanism of action, which does not disrupt cerebrovascular integrity like anti-A β antibodies.

Likewise, the incidence of treatment-emergent ARIA-H in patients without MCHs at screening (5%) is within the range for placebo in long-duration studies such as CLARITY.

Considering the overlap in the pathophysiology of ARIA-E and ARIA-H, the incidence of ARIA-H in this on-going Phase 3 study may be similar between the simufilam and placebo treatment arms.

CONCLUSIONS

This interim neuroradiologic evaluation of blinded Week-40 MRIs from 180 patients in the REFOCUS-ALZ Phase 3 clinical study suggests simufilam is not associated with **ARIA-E emergence.** The incidence of new ARIA-H in this blinded dataset is consistent with other placebo reports. New MCHs occurred predominantly in patients with preexisting MCHs: 38% of patients with pre-existing MCHs vs. 5% of patients without pre-existing MCHs.

MCHs. Twenty patients with MCHs at screening exhibited new MCHs at Week 40 (14 had 1-4, and 6 had \geq 5).

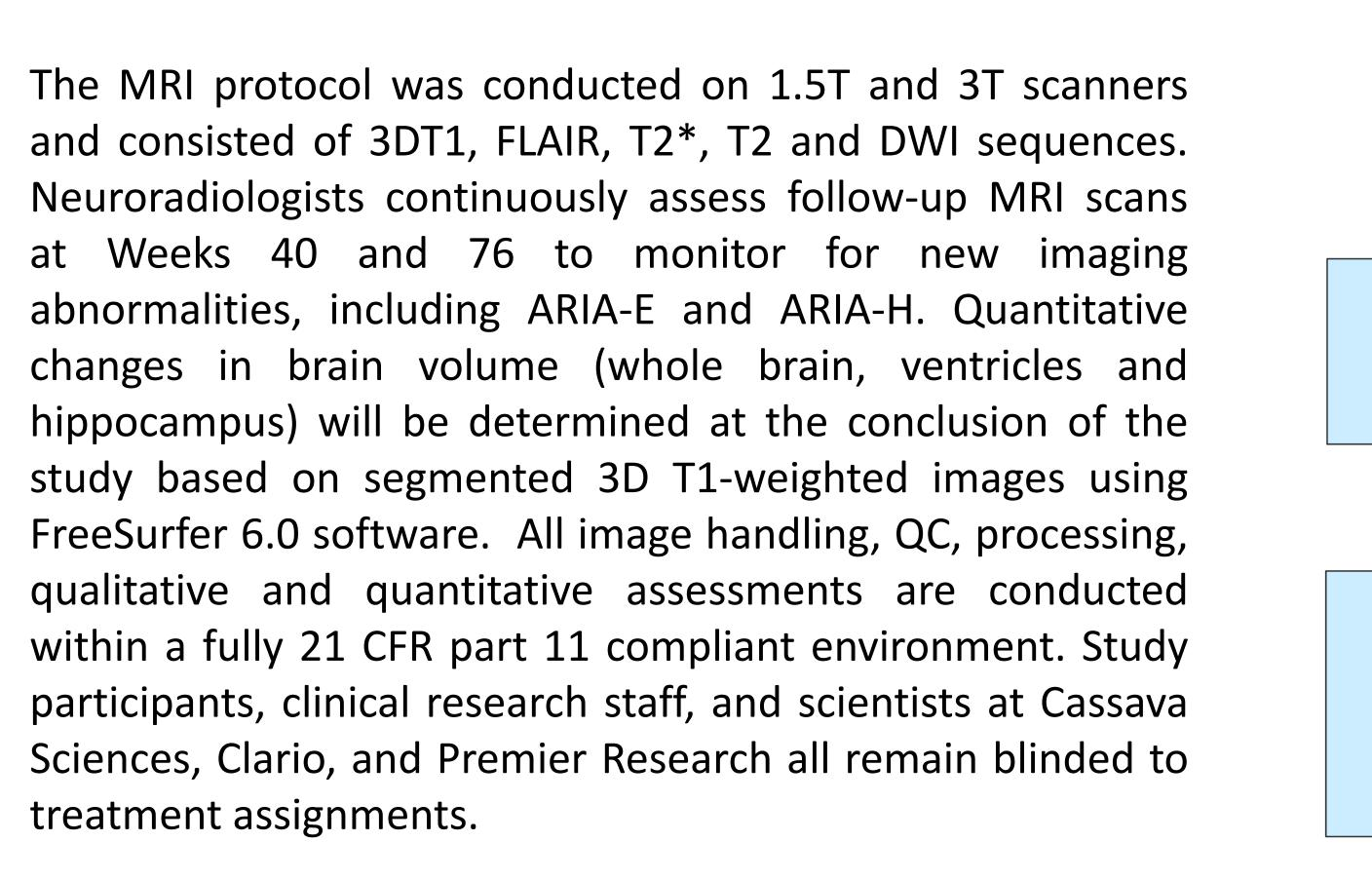

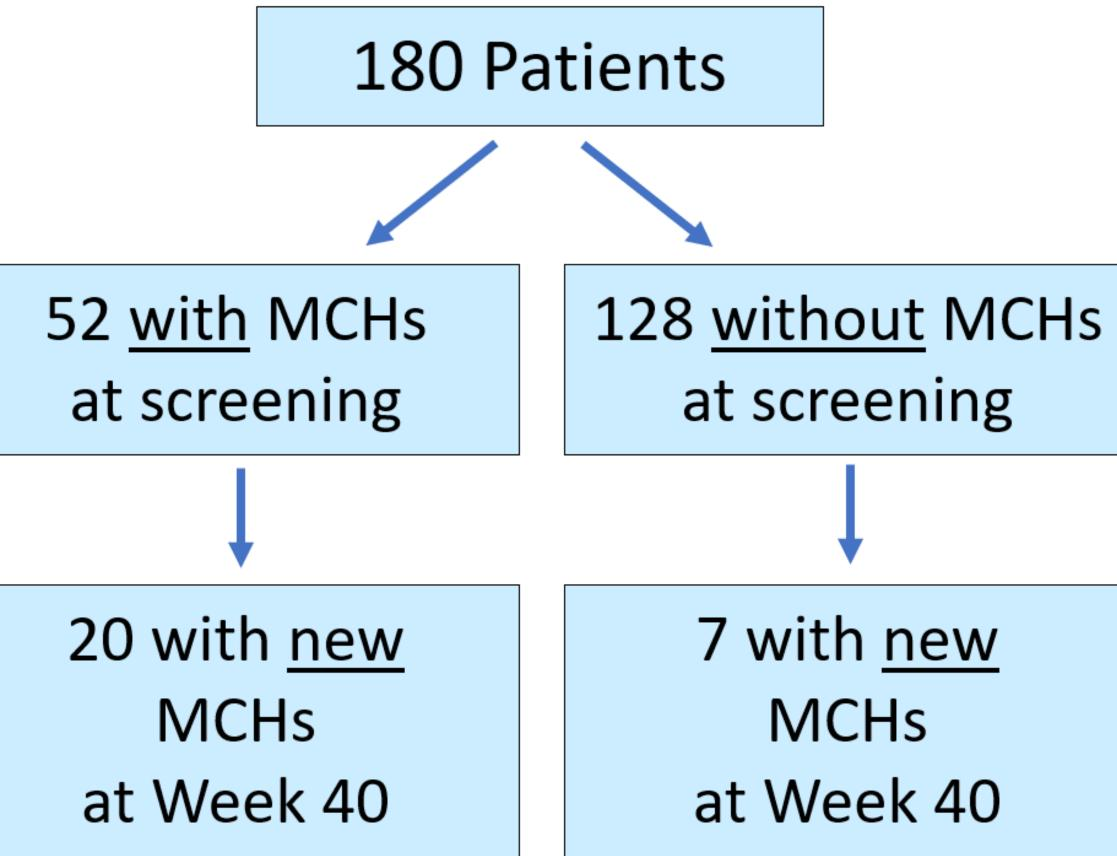

REFERENCES

- 1. Jack C, Bennett D, Blennow K, et al (2018) NIA-AA Research Framework: Toward a biological definition of Alzheimer's disease; Alzheimer's and Dementia 14(4):535-562
- 2. Hampel H, Elhage A, Cho M, et al (2023) Amyloid-related imaging abnormalities (ARIA): radiological, biological and clinical characteristics; BRAIN (Epub ahead of print, JUN 2023)
- 3. Abushakra S, McLaine R, Barakos J, et al (2023) Prevalence of cerebral MCHs and CSS in APOE4/4 homozygotes with early AD; AAIC2023 poster 82916
- 4. Van Dyck CH, Swanson C, Aisen P, et al (2022) Lecanemab in early AD; NEJM 29 NOV 2022